

Figure 2. Primary Outcome

Late Lumen Loss

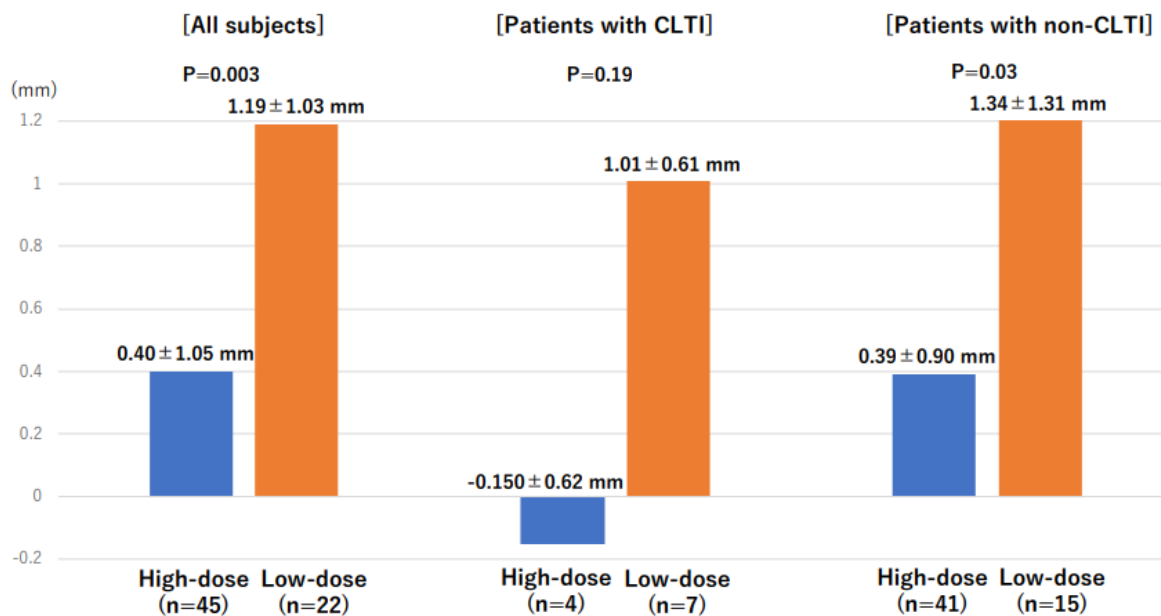

Figure 3.

Case 1. 69 yrs, Male



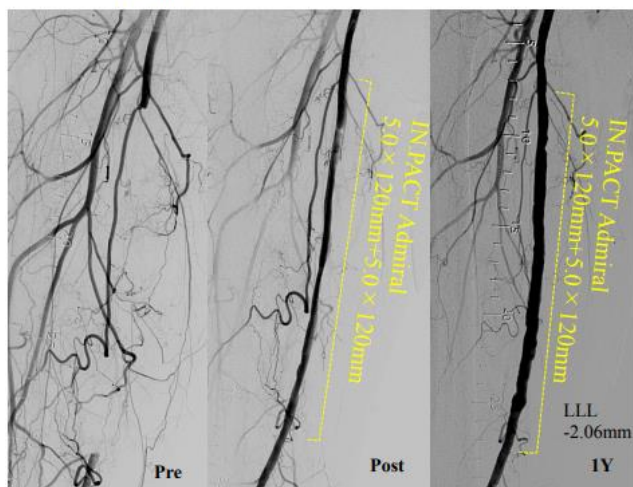

Case 2. 79 yrs, Male

